# Can We Avoid A Protective Stoma And Improve Functional Results After Surgery For Rectal Cancer? Reinforced And Delayed Colo-Anal Anastomosis: A New Technique Observational Study About 5 Cases

# Said Aitlaalim1, Mohamed AL Amine EL Mouden<sup>2\*</sup>, Younes Aggouri<sup>3</sup>, Ayman Jbilou1, Issam Yazough1 and Anas Ahallat1

1 University Professor in Visceral Surgery, Abdelmalek Essaadi University Faculty of Medicine and Pharmacy, Tangier, Morocco

2Surgery Resident. Abdelmalek Essaadi University Faculty of Medicine and Pharmacy, Tangier, Morocco

3University Professor in Humain Anatom, Abdelmalek Essaadi University Faculty of Medicine and Pharmacy, Tangier, Morocco

### \*Corresponding Author:

Said Aitlaalim, University Professor in Visceral Surgery, Abdelmalek Essaadi University Faculty of Medicine and Pharmacy, Tangier, Morocco.

### **Authors' contributions:**

Aitlaalim S, Aggouri Y, Ahallat A, Jbilou A and Mouden M AL A EL<sup>3</sup>. All the authors are equally contributed to this work

Received Date: 26 Jun 2023 Accepted Date: 20 July 2023 Published Date: 14 August 2023

### 1. Introduction

Colorectal cancer is a common cancer, accounting for nearly 10% of all cancers (Source: Globocan 2020), and ranking first among digestive cancers. More specifically, cancer of the rectum represents between 30% and 40% of colorectal cancers. Its treatment is mainly based on a surgical approach, but this could potentially lead to functional troubles, particularly digestive, urinary and sexual, as well as psychological side effects, especially if the body image is altered by an ostomy, even if temporary. Preservation of anal sphincter function is the main issue in this surgery, especially for cancers of the lower rectum, for which a colo-anal anastomosis is often necessary to meet the carcinological requirements of mesorectal resection, but with often mixed functional results.[1,2,3,4]

Specifically with the aim of avoiding a protective stoma and improving functional results after colo-anal anastomosis we propose a modification of the colo-anal anastomosis technique, which will be performed in two stages with sphincter reinforcement, which has been nicknamed delayed and reinforced colo-anal anastomosis. This article aims to describe this new surgical procedure and to evaluate the first functional and surgical results.

### 2. Materials And Methods

The study is of an observational and descriptive nature and will run for two years, from January 2019 to December 2020.

### **Inclusion criteria:**

- Patients with adenocarcinoma of the lower rectum within 6 cm of the anal margin confirmed by digital rectal examination and rigid rectoscopy plus biopsy.
- Patients who have received their radio-chemotherapy sessions according to the classic protocol (50 Gy divided into 25 sessions over a period of 5 weeks) or the short protocol (25 Gy in 5 days).
- Patients re-evaluated by CT-PET and pelvic MRI.
- Patients with a preserved anal sphincter based on MRI and DRE data.
- All patients were informed of the experimental nature of the study and signed a consent form.

### **Evaluation criteria:**

- The possibility of avoiding a protective stoma.
- Assessment of anal continence according to the KIRWAN classification [5].
- Assessment of the degree of satisfaction in these patients.
- Monitoring modality:
- One consultation every month for 3 months.
- Then a consultation every three months for the first year.
- Then a consultation every 6 months during the second year.

### First surgical step:

### Preoperative management of patients:

The surgical procedure is performed between 8 and 10 weeks after the last course of radiotherapy. A macrogol-based colonic preparation is started 3 days before the surgery. The last 24 hours before surgery the colonic preparation is stopped by allowing a diet in the form of a boiling water.

### Surgical technique:

All patients were operated on laparoscopically, under general anesthesia (GA) in the supine position, with the left arm at the side of the body and the legs spread. The main operator was positioned on the right of the patient, the first assistant on his left and the second assistant between the patient's legs. The first operation consists of the creation of a pneumoperitoneum by open coelio with the introduction of a first 10 mm trocar above the

umbilical which serves as a trocar for the  $30^{\circ}$  optic camera. A second 10 mm trocar is introduced in the right iliac fossa, and a third 5 mm trocar in the right flank, and a 5 mm trocar in the hypogastric area.

### 3.1. Abdominal Time

After exploration of the abdominal cavity for peritoneal carcinosis or liver metastases, the surgical procedure is started by tilting the greater omentum upwards over the transverse colon and pushing the entire bowel to the right by adjusting the position of the operating table with a roll to the right and a Trendelenburg position, which allows the entire left mesocolon, Treitz's angle and the promontory to be exposed downwards.

Ligation of the inferior mesenteric artery is done 1cm from its origin preserving inferior mesenteric and hypogastric innervation at this level. The inferior mesenteric vein is transected at the left edge of the D4. This vein may not be transected if section of the left superior colonic artery and vein allows sufficient lowering of the colon to the perineal region. Mobilization of the left colonic angle is carried out from the inside outwards through Toldt's fascia under the inferior mesenteric vein, taking particular care not to injure the lower edge of the pancreas and after individualization of the ureter.

### 3.2. Pelvic Time

Extra-fascial posterior, anterior and lateral dissection of the rectum allowing total resection of the mesorectum.

### 3.2.1. Perineal Time:

Tumour resection

The last operative step is the perineal step where the anal margin is exposed and the rectal mucosa is cut 1 cm below the lower pole of the tumour, preserving as much as possible the ilio-pectineal line and carrying out the dissection upwards until it joins the dissection plane carried out by laparoscopy.

### The surgical specimen is extracted trans-anally.

### Making a musculoserosal flap

After colonic sectioning 20-25 cm upstream of the tumour, an 8 cm long colonic segment is removed from the healthy part of the colon. The sectioned colonic segment is stripped of its epiploic fringes, then incised vertically to obtain a rectangle (figure 1), then stripped of its mucosa and submucosa, leaving only a musculoserosal flap by scraping with a scalpel blade. The flap is then placed in a cup containing saline.

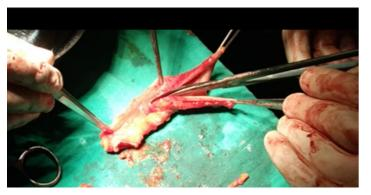

### Figure 1: vertical sleeve incision.

The musculoserosal sleeve is obtained by folding the musculoserosal flap over itself, which is then fixed by separate stitches with 3/0 absorbable sutures. The muscular side is on the outside. (figure 2).

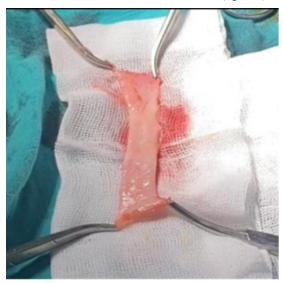

Figure 2: folded muscle sleeve.

### Making a pericolic sleeve

The next step consists of applying this musculoserosal sleeve 5cm from the distal part of the lowered colon, taking care to pass it over Riolan's arch and in contact with the colonic wall, and making it go around the lowered colon one and a half times (figures 3 a,b)and calibrated around a Foley catheter 16fr.

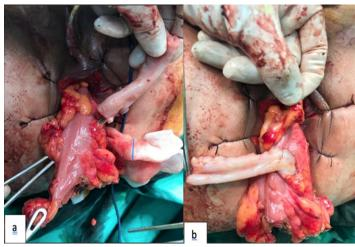

Figure 3(a,b): sleeving procedure.

### Performing the colo-perineal anastomosis

Finally, the last operation consists of performing a colo-perineal anastomosis in the manner of a perineal stoma by invaginating the end of the lowered colon and fixing the perineal stoma by separate stitches with 3/0 absorbable thread (figure 4)

http://acmcasereports.com/ Volume 11 Issue 3 Page 02

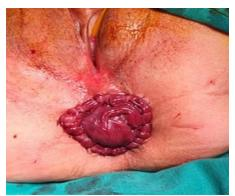

Figure 4: appearance of the colo-perineal anastomosis.

### 3.3. We did not perform a protective stoma in all patients

### Post-operative management of patients:

All patients received thrombo-prophylaxis based on low molecular weight heparin in preventive dose, and early and progressive reintroduction of food as well as early mobilization from the first postoperative day of the patient. In addition to the classic daily postoperative clinical examination, particular attention will be paid to the appearance and coloring of the anastomosed colon at the perineal level. Irrigation with warm saline is performed from the second postoperative day onwards in all patients. The equipment used for this irrigation is a Foley catheter and a 50cc syringe or an adapted irrigation system. Irrigation is started with 200 cc of lukewarm water on the first day, then 200 cc/day is added up to 1 to 1.5 liters/day. The frequency is set at one irrigation every 24 hours. Patients can be discharged from the 3rd postoperative day on condition that the technique of colonic irrigation is well assimilated by the patient himself or by a member of his family.

### Second stage of surgery: Performing a colo-anal anastomosis

On an outpatient basis and on the tenth postoperative day. The patient is operated on under spinal anesthesia, in the waist position, through a perineal approach in 2 stages:

### **Colonic section**

**Table 1:** Characteristics of patients with outcome of surgery and functional results at 6 months.

	Sexe	Age	Location	Recule	Clavien-dindo**	Kirwan	Level of satisfaction
Case 1	Female	63	4cm from MA*	14months	Grade 1	A	Very good satisfaction
Case 2	Female	57	2cm from MA	24months	Grade 1	В	Good satisfaction
Case 3	Female	76	3cm from MA	24months	Grade 1	В	Good satifaction
Case 4	Male	68	2cm from MA	10 months	Grade 3	С	Moderate satisfaction
Case 5	Female	49	3cm from MA	7 months	Grade 1	A	Very good satisfaction

<sup>\*</sup>Margin anale

After removal of the sutures, we start with a gentle dissection of the adhesions between the anal canal and the colonic stump, which we will free and uninvaginate. The lowered colon thus mobilized, the externalized colonic end is then resected up to the pectineal line.

### Colo-anal anastomosis

The colo-anal anastomosis is made manually, in separate stitches, with 3/0 slow resorption suture, between the entire colonic wall and the top of the anal canal at the pectineal line. At the end of the operation, the anastomosis is reintegrated into the anal canal and disappears from view (figure 5).

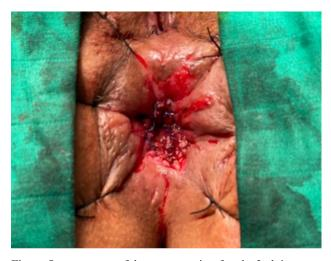

**Figure 5:** appearance of the anastomosis: after the 2nd time.

The patient is discharged from hospital the same day or the day after the operation.

### 4. Results

Our study included 5 patients, 4 women and 1 man with a mean age of 62.6 years. The average follow-up was 15,8 months (minimum 7 months and maximum 24 months).

<sup>\*\*</sup> Clavien-dindo classification

### Post-operative follow-up:

4 of the selected patients had simple post-operative follow-ups, they left the department on day 3 post-op. One patient presented a localized ischemia of the perineal stoma on the second postoperative day without general signs of sepsis, treated by surgical revision on the third postoperative day under spinal anesthesia by the resection of approximately 3 cm of a necrotic colonic end and by the creation of a colo-anal anastomosis while keeping the pericolic reinforcement sleeve. The second stage of the operation was not used in this patient (Table 1).

### **Protective stoma:**

In all 5 cases the protective stoma could be avoided.

Functional results of sphincter continence and degree of satisfaction:

Table 1 There was a progressive improvement in functional anal continence results over time.

2 patients were classified as Kirwan grade A at 7 months and 14 months follow-up with very good satisfaction

2 patients were classified as Kirwan Classification grade B over a followup of 24 months with good satisfaction.

1 patient was classified as Kirwan Grade C with occasional soiling and improved after irrigation with moderate satisfaction.

### 5. Discussion

The third main concern after the carcinological result and the sphincter conservation of the cancer of the lower rectum is to be able to avoid the realization of a stoma, even transitory, and also to improve the postoperative functional result. In the light of published results, we have speculated about the improvement of functional results after resection of tumors of the lower rectum, by associating the principle of sphincter reinforcement by a Musculo serosal flap, as described during CPC after PAA according to Shmidt [6], this time with sphincter in place. In addition, and taking into account the complications inherent in the stoma and its psychosocial repercussions on the patients, even temporary, and with a view to avoiding it during surgery for cancer of the lower-middle rectum, this new surgical procedure consisting of the creation of a primary perineal stoma associated with daily irrigation followed by a colo-anal anastomosis has multiple advantages which have been identified in our study:

- Possibility of avoiding a temporary stoma and its own morbidity.
- Effective monitoring and control of the viability of the perinealy stomached colonic stump and thus early detection and treatment of necrosis of the lowered graft.
- Sufficient time to secure adhesions between the colon and the pelvic wall thus reducing the risk of anastomotic fistula.
- Avoid abdominal scarring after restoration of stoma continuity.
- · Reduce hospital stay.
- To improve the results of anal continence described as satisfactory in our study.
- Finally, the different operative steps fully respect the principles of oncology.

### The preliminary results of our study are very encouraging.

A comparative study between reinforced and deferred colo-anal anastomosis and classic colo-anal anastomosis, is currently underway in our surgical department.

### 6. Limitations

- the retrospective nature of the study.
- limited number of patients.

### 7. Conclusion

The reinforced and deferred colo-anal anastomosis is a simple and reproducible surgical technique that respects the principles of rectal cancer surgery. It is a promising technique, avoids a temporary stoma, reduces morbidity, has an aesthetic advantage by avoiding stomal scarring, reduces the hospital stay and improves anal continence. The results of this study are very encouraging. Further evaluation on a larger panel of patients is needed to validate it as a therapeutic option for lower-middle rectal cancer. A comparative study between RDCAA and conventional colo-anal anastomosis is currently underway in our surgical department.

### What is already know on this topic:

- poor results of lower rectal cancer surgery.
- protective ileostomy morbidity
- What this study adds:
- improve functional outcomes of lower rectal cancer surgery
- avoid protective ileostomy

### **References:**

- Hida J, Yoshifuji T, Matsuzaki T, et al. Long-term functional changes after low anterior resection for rectal cancer com- pared between a colonic J-pouch and a straight anastomosis. Hepatogastroenterology 2007; 54: 407-13.
- Joo JS, Lat ulippe JF, Alabaz O, Weiss EG, Nogueras JJ, Wexner SD. Long-term functional evaluation of straight coloanal ana- stomosis and colonic J-pouch: is the functional superiority of colonic J-pouch sustained? Dis Colon Rectum 1998; 4: 740-6.
- 3. Lasser P, Dubé P, Guillot JM. & Elias, D. Pseudocontinent perineal colostomy following abdominoperineal resection: technique and findings in 49 patients. European Journal of Surgical Oncology (EJSO). 2001; 27(1): 49-53.
- M Pocard 1, L Sideris, F Zenasni, P Duvillard, V Boige, D Goéré, et al. Functional results and quality of life for patients with very low rectal cancer undergoing coloanal anastomosis or perineal colostomy with colonic muscular graft. Eur J Surg Oncol,. 2007; 33(4): 459-462.
- Kirwan WO, Turnbull RB, Jr., Fazio VW, Weakley FL. Pullthrough operation with delayed anastomosis for rectal cancer. Br J Surg. 1978: 65(10): 695-698.
- 6. Schmidt E. The continent colostomy. World J Surg. 1982; 6: 805-9.