

Radiotherapy As A Treatment Of Hairy Cell Leukemia: A Case Report

Vicente Tormo Ferrero^{1*} and Antonio Martínez Caballero²

¹Radiation Oncology Service of the Sant Joan Universitary Hospital, Alicante, Spain

²Nuclear Medicine of Clinica Benidorm, Alicante, Spain

*Corresponding author:

Vicente Tormo Ferrero,

Radiation Oncology Service of the Sant Joan Universitary Hospital, Alicante, Spain, Ctra. Nnal. 332 Alicante-Valencia, s/n 03550,

Tel: 034673772246,

E-mail: vicente.tormo@hotmail.com

Received Date: 11 Apr 2023

Accepted date: 05 May 2023

Published Date: 11 May 2023

1. Introduction

Hairy cell leukemia is an unusual cancer of the blood. It affects B cells, the cause of this disease is unknown. It affects men more often than women. The average age of diagnosis is 55 years old. It is considered a chronic lymphatic leukemia because it may never completely disappear, although treatment can lead to remission for years. The diagnosis of this disease is based on morphology of the leukemic cells (hair-like) in either the peripheral blood or the bone marrow biopsy and immunophenotypic profile (express CD11c, CD25, CD103 and CD123 and display bright CD20 but negative for CD5). Patient age, hemoglobin level and massive splenomegaly are associated with a worse prognosis [2]. The decision to treat depends on symptoms of bone marrow failure (anemia, thrombocytopenia, infection), splenomegaly that can cause digestive symptoms and decline in peripheral blood counts. If massive splenomegaly occurs the treatment is splenectomy or palliative irradiation on the splenic volume to improve peripheral blood counts.

A common regimen would be 1 Gy given three times per week to a total dose of about 5 to 10 Gy [3]. The initial treatment more used is chemotherapy (purine nucleoside analog with or without monoclonal antibody). The node affection is rare but the advent of non invasive imaging revealed that more patients have intra-abdominal lymph node enlargement than was initially appreciated. Patients to relapse require retreatment with more chemotherapy or refer for immunotoxin conjugate therapy. In addition to relapse, there are patients who develop resistant disease or fail to respond to initial therapy. Despite the high percentage of durable complete remissions with modern therapy, the long-term disease-free survival curves have not reached a plateau [2].

2. Case Report

A 46 year-old man with a history of high blood pressure, diabetes type II and subarachnoid haemorrhage was diagnosed of hairy cell leukemia in April 2005 and the splenectomy was performed with an haematological partial response. A PET-CT was done in May 2006 showing some nodes in mediastinum, celiac trunk and a big retroperitoneal mass (SUV max 7.5g/ml). A biopsy of these mass confirmed the abdominal progression of the hairy leukemia. He also received 8 cycles of chemotherapy with deoxycytidine (4 mg/m² every two weeks) between May and October 2006 and a partial haematological response and not retroperitoneal mass response were obtained (PET-CT on October 2006: retroperitoneal mass without changes in size and SUV max 10g/ml). We decided to carry on with chemotherapy using Rituximab-deoxycytidine by 8 cycles between October 2006 and May 2007. We obtained a complete haematological response but on May 2007 PET-CT (Figure 1A).

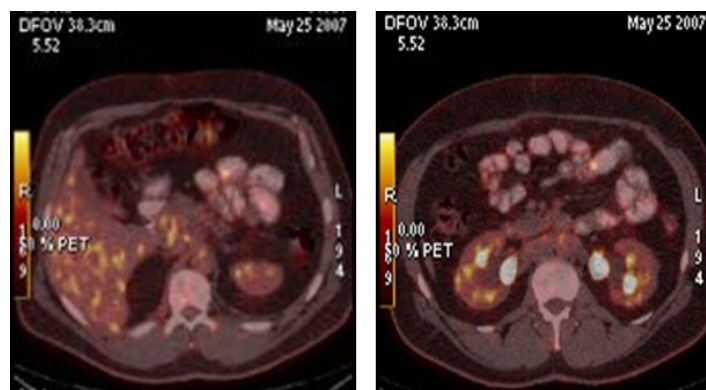

Figure 1A

The retroperitoneal mass was significantly smaller with SUV max 4g/ml. At this point we decided to use the radiation therapy because of the retroperitoneal mass persistence in PET-CT despite the use of chemotherapy.

Between the 10th and 31th of August 2007 we irradiated the retroperitoneal mass volume with 2 cm of margin to a total dose of 30 Gy fractionated in 2 Gy per day 5 days a week by two conformed fields antero-posterior and postero-anterior (Figure 2).

Annals of Clinical and Medical Case Reports

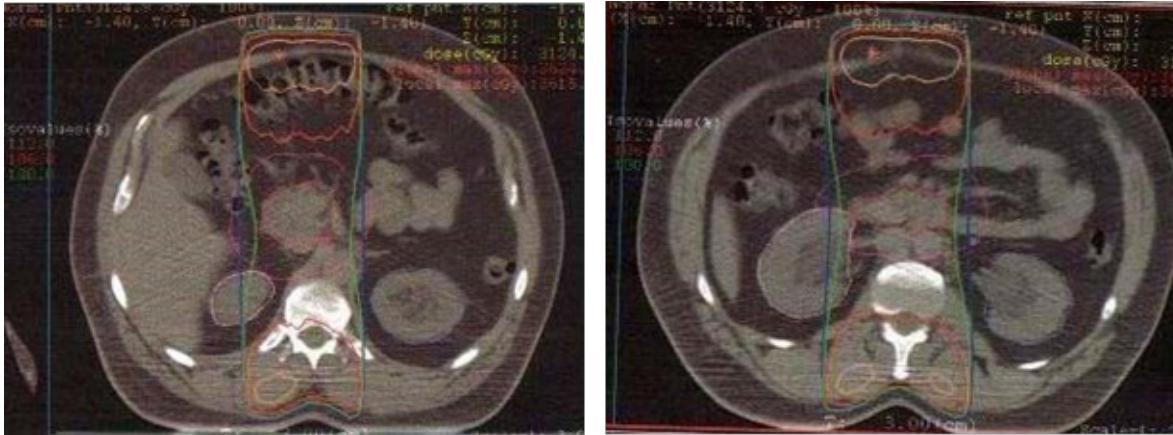

Figure 2

We used a linear accelerator with photons of 15 MV energy. The acute toxicities during radiotherapy treatment were abdominal distension and dyspepsia Grade 1 and not chronic toxicity appeared. We continued chemotherapy treatment with Rituximab during 2 years. Patient was followed every three months with blood test and image control. On January 2008 we realized PET-CT (Figure 1B) without pathologic raising and consecutive PET-CT have been negatives until last revision in June 2011.

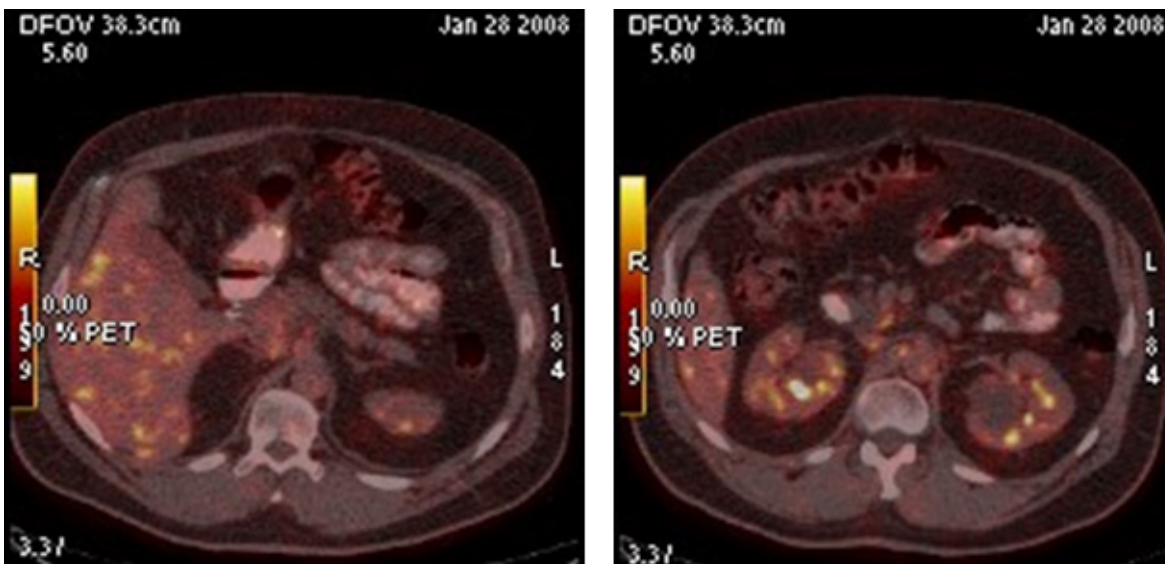

Figure 1B

3. Discussion

The initial treatment for hairy cell leukemia disease is based on purine nucleoside analogs (cladribine or pentostatin). Cladribine has generally been regarded as the treatment of choice, with pentostatin being recommended for those in relapse. The recent long-term data support the fact that these agents are indeed equivalent. The overall complete response rate of patients in first relapse receiving a purine nucleoside analog approximates 69%.

Purine nucleoside analogs chemotherapy treatment produces remarkably high remission rates (91%) and high rate of complete remission (75-90%) [4,5]. Despite the improved in overall survival rate with these purine nucleosid analogs, relapse rate of approximately 30% to 40% occurs in

long term follow up studies [6-10]. Patients who have relapsed have been successfully treated with combined chemo-immunotherapy using rituximab and a purine nucleoside analog at relapse [11]. Several reports indicate that minimal residual or resistant disease after induction therapy with a purine nucleoside analog can be eradicated by monoclonal therapy (rituximab) [2]. Innovative targeted therapy using immunotoxin conjugates has been successfully applied to patients with purine analogresistant disease (LMB-2 recombinant immunotoxin directed against CD25 or BL22 recombinant immunotoxin directed against CD22). Combined therapy may take advantage of the incorporation of an immunotoxin conjugate after initial cytoreductive therapy with a purine nucleoside analog [12]. Radiotherapy is only used as a palliative treatment for these patients when the splenomegaly produces symptoms.

Annals of Clinical and Medical Case Reports

The hairy cell leukemia affected nodes are frequently chemotherapy resistant instead they are sensitive to radiotherapy. However the radiotherapy advantage is poor for patients with big mass volume and progressive disease. There are not consolidated orders to use radiotherapy as an adjuvant treatment for these patients in the scientific literature. This patient achieved a good treatment response and we decided to give radiation therapy for complete treatment over the retroperitoneal residual mass volume, because we wanted to obtain a long-term or definitive local control, as well as we used to treat the low grade lymphomas.

We have demonstrated that radiotherapy is an effective treatment in hairy cell leukemia patients who shows local nodes enlargement that not response to chemotherapy. Therefore we think that adjuvant radiotherapy can be used for some specific cases like the case we show.

References

1. San Miguel JF, Sánchez-Guijo FM: Cuestiones en Hematología (ed 2): Síndromes Linfoproliferativos Crónicos. Madrid, Elsevier, 2003, pp 113-114.
2. Grever MR: How I treat hairy cell leukemia. *Blood* 115:21-28, 2010.
3. Pérez CA, Halperin EC, Brady LW: Principles and practice of radiation oncology (ed 5): Non-Hodgkin's Lymphoma. Philadelphia, MD, Williams & Wilkins, 2008, pp 1786-2140.
4. Grever M, Kopecky K, Foucar MK, et al: Randomized comparison of pentostatin versus interferon alfa-2a in previously untreated patients with hairy cell leukemia: an intergroup study. *J Clin Oncol* 13(4):974-982, 1995.
5. Saven A, Burian C, Koziol JA, Piro LD: Long-term follow-up of patients with hairy cell leukemia after cladribine treatment. *Blood* 92(6):1918-1926, 1998.
6. Chadha P, Rademaker AW, Mendiratta P, et al: Treatment of hairy cell leukemia with 2chlorodeoxyadenosine (2-CdA): long-term follow-up of the Northwestern University experience. *Blood* 106(1):241-246, 2005.
7. Johnston JB, Eisenhauer E, Wainman N, Corbett WE, et al: Long-term out-come following treatment of hairy cell leukemia with pentostatin (Nipent): a National Cancer Institute of Canada study. *Semin Oncol* 27(suppl 5):32-36, 2000.
8. Flinn IW, Kopecky KJ, Foucar MK, et al: Long-term follow-up of remission duration, mortality and second malignancies in hairy cell leukemia patients treated with pentostatin. *Blood* 96(9):2981-2986, 2000.
9. Else M, Dearden CE, Matutes E, et al: Long-term follow-up of 233 patients with hairy cell leukemia, treated initially with pentostatin or cladribine, at a median of 16 years from diagnosis. *Br J Haematol* 145(6):733-740, 2009.
10. Goodman GR, Burian C, Koziol JA, et al: Extended follow-up of patients with hairy cell leukemia after treatment with cladribine. *J Clin Oncol* 21(5):891-896, 2003.
11. Else M, Osuji N, Forconi F, et al: The role of rituximab in combination with pentostatin or cladribine for the treatment of recurrent/refractori hairy cell leukemia. *Cancer* 110(10): 2240-2247, 2007.
12. Kreitman RJ, Pastan I: Immunotoxins in the treatment of refractory hairy cell leukemia. *Haematol Oncol Clin North Am* 20(5):1137-1151, 2006.