Annals of Clinical and Medical Case Reports

Case Report

ISSN: 2639-8109 | Volume 8

Mandibular AV Malformation: Life-Threatening Bleeding from the Mouth Managed by Endovascular Intervention Complicated by Acute Ischemic Stroke on Table. Case Report

Mohammed Habib1*, Mohammed Hillis², Aghayed Almobayed³, Mohanned Alhadad⁴, and Khaled Alkhodari⁵

¹Head of Cardiology Department, Alshifa hospital

²Consultant Congenital Cardiovascular Anomaly, Alshifa Hospital

³Head of Maxillofacial Surgery Department, Alshifa hospital

⁴Vascular Surgery Department. Alshifa Hospital

⁵Cardiology resident, Alshifa hospital

*Corresponding author:

Mohammed Habib, Head of Cardiology Department. Alshifa hospital, Palestine, E-mail: cardiomohammad@yahoo.com Received: 18 Dec 2021 Accepted: 03 Jan 2022 Published: 10 Jan 2022 J Short Name: ACMCR

Copyright:

©2022 Mohammed Habib. This is an open access article distributed under the terms of the Creative Commons Attribution License, which permits unrestricted use, distribution, and build upon your work non-commercially.

Citation:

Mohammed Habib, Mandibular AV Malformation: Life-Threatening Bleeding from the Mouth Managed by Endovascular Intervention Complicated by Acute Ischemic Stroke on Table. Case Report. Ann Clin Med Case Rep. 2022; V8(5): 1-5

1. Abstract

Arteriovenous malformations (AVM) of mandibula are rare abnormal congenital vascular condition that can result in serious complications. Although, various treatment options have been advocated in the literature, there seems to be no complete consensus on a suitable treatment option in these cases. Here, we describe a case of mandibular AVM, who has presented with massive oral bleeding, treated successfully by embolization of the bilateral external carotid arteries and the left superior thyroid artery. During the procedure, the patient developed symptoms of acute ischemic stroke that was diagnosed and managed during the same session by endovascular techniques.

2. Introduction

Mandibular arteriovenous malformations (AVMs) are very rare congenital vascular anomalies. The incidence of vascular anomalies accounting about 1% of all vascular lesions, and only 5% of them occur in the mandibula [1]. The major symptoms are massive bleeding after tooth extraction or recurrent spontaneous bleedings [2]. While treatment is unneeded for small and asymptomatic mandibular AVMs, the symptomatic AVMs should be treated with surgery, embolization, or both [3]. We present a case with recurrent http://acmcasereports.com

spontaneous bleedings due to a large mandibular AVM refractory to surgical ligation of left proximal external carotid artery four years ago.

3. Case Presentation

A 27-year-old male dentist who has a huge mandibular AVM for the last five years. During this period, the patient had his first bleeding four years ago that was managed by the left external carotid artery ligation. After that, he had a CT angiography that showed a huge left mandibular AVM. The patient was advised to totally control the AVM by endovascular intervention, yet he did not seek advanced management for his case. This time, the patient has presented to the emergency room of Al-Shifa Hospital (Gaza, Palestine) due to a sudden massive mouth bleeding. He was controlling the bleeding by clinching his mouth. Upon arrival, the patient was hemodynamically unstable, the blood pressure was 85/40 mmHg and heart rate of 120 beat per minute. Subsequently, two large-pore IV cannulas were inserted and blood samples was drawn. Hemoglobin level was measured at 7,2 g/dL and blood transfusion was given (6 Units of RBC), creatinine level:1.7, IV fluids was started. As a result, maxillofacial and vascular surgeons were called to control the bleeding and they preferred the urgent head and neck Angiography CT and endovascular management.

Urgent CT angiography confirmed the presence of a large AVM fed by a branch of the right and left external carotid arteries branches and left thyroid artery (Figure 1)

The patient Urgently patient transferred to endovascular catheterization unit. After insertion 6 French femoral sheath in the right femoral artery access, the left common carotid artery was engaged by Right Judkin's catheter. Then, selective cannlation of the left external carotid artery was done followed first selective angiography of the left external carotid angiography suggested huge AVM in left mandibular was seen (Figure 2a). Due to previous ligation and multiple branches and large nidus, micro-catheter could not be selectively placed in the nidus. (Figure 2b). So, the left maxillary artery branches were embolized by multiple coils (figure 2c). and the origin of the left external carotid artery was occluded us-

ing Patent Ductus Arteriosus (PDA) (4/6 mm amplatzer) device (Figure 2d). Then bleeding still continue and embolization insufficient. So that Right carotid artery angiography was done and suggested that the AVM in the left mandibula was also fed from the right facial artery. As a result, the right external carotid artery was occluded using PDA (6/4mm amplatzer) device (Figure 2f,2g). Control Brain CT angiography in the next day suggested totally occluded in bilateral external carotid arteries (Figure 3). During the procedure, the bleeding did not stop, and it was controlled by the assistance of the patient by clinching his mouth, and pRBCs transfusion was continuous along the procedure and a total of six units were transfused. Additionally, the patient developed right side hemiplegia and he was diagnosed with acute ischemic stroke; thus, mechanical thrombectomy in the same session was done to remove small thrombus from left middle cerebral artery and complete reversal of symptoms was noted.

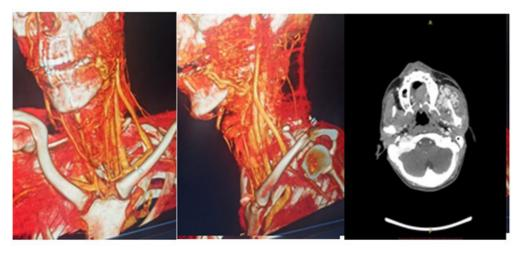

Figure 1: CT of head and neck: huge left mandibula AVM with multiple collateral from left and right external carotid arteries branches and left thyroid artery.

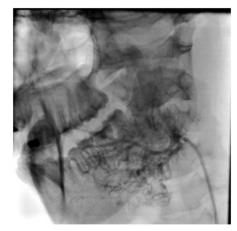

Figure 2a: AVM in left mandibular

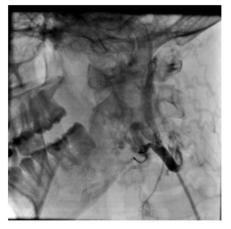

Figure 2b: previous ligation in external carotid artery

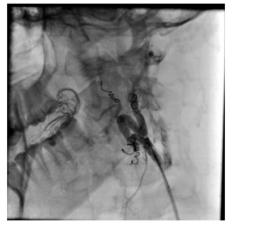

Figure 2c: multiple coils in left External carotid artery branche

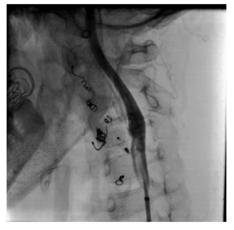

Figure 2d: PDA device in ostial left External carotid artery

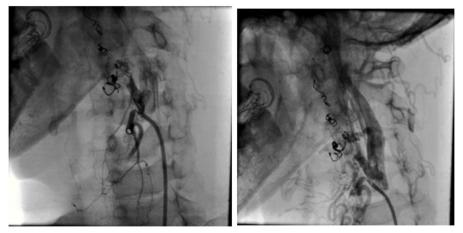

Figure 2e: left superior thyroid artery collateral to left mandibular artery and successful coil embolization

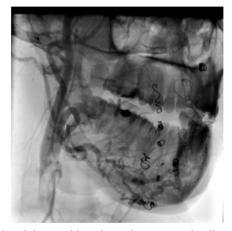

Figure 2f: Selective right carotid angiography suggested collateral from right mandibular artery to left mandibular artery.

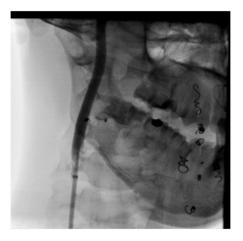

Figure 2g: PDA device in deployed at ostial Right External carotid artery.

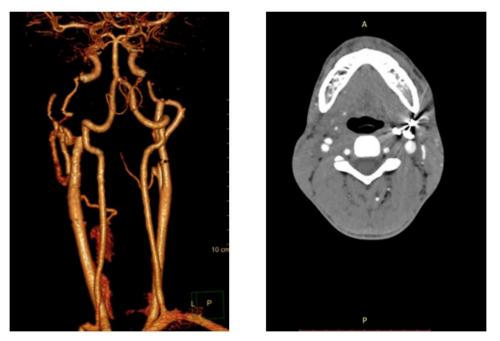

Figure 3: Control Brain CT angiography: totally occluded in bilateral external carotid arteries.

4. Discussion

To the best of our knowledge this is the first case in literature that was treated successfully using PDA device to control life treating bleeding from the mouth due to left mandible AVM by occlusion of bilateral external carotid arteries and coil embolization for the left superior thyroid artery after previous ligation of the proximal left external carotid artery. On the other hand, the procedure was complicated by acute ischemic stroke that was managed by thrombus aspiration from the left middle cerebral artery. AVMs are the most common high-flow lesions, frequently identified in the limbs, head and neck. However, lesions of the oral and maxillofacial regions are very rare. AVMs have been reported in the maxilla, but at half the frequency of AVMs in the mandible. AVMs of the mandibula are relatively rare, with fewer than 200 cases reported in the literature [4]. Mandible is much denser and thicker than that the maxilla, so blood pressure in the varix of mandible is higher. So that, there is a difficulty in controlling emergency bleeding in the AVM of the mandible by local pressure only [5]. If the AV shunts exists, embolic material could pass through the internal jugular vein, resulting in pulmonary embolism [6-10]. As a result, embolization using coils or vascular plug accompanied with endovascular embolization is more effective. In our case we used the embolization material, coils and PDA device, and we did not use alcohol particles that have a risk of passing through the internal jugular vein leading to pulmonary embolism. Despite that during embolization of left external carotid artery left sided hemiplegia was happened and treated urgently by aspiration of thrombus from left middle cerebral artery. Wu et al. [11] show that proximal ligation in 9 (~30%) of 29 patients treated for AVM of the auricle but that the condition was exacerbated in all patients with 8 requiring auricular resection and 1 requiring additional treatment. They excluded proximal ligation from treatment options for AVM, because it makes subsequent trans-catheter treatments difficult and failure. Slaba et al [12]. evaluated 25 patients with AVM of the tongue and reported that 3 (25%) of the 12 symptomatic patients who underwent ipsilateral external carotid artery ligation at another facility showed marked development of collateral network. In addition, Yamamoto et al. [13] reported a case in which TAE was performed for AVM of the mandible via the maxillary artery, facial artery, lingual artery, and ocular artery but was not effective due to the development of collateral network from the internal carotid artery and vertebral artery Although surgery alone is not recommended, a combination of surgery with endovascular embolization (including sclerotherapy) can be recommended depending on the case.

5. Conclusion

Endovascular treatment by embolization is performed using various approaches and embolic agents selected depending on the facility and the patient's characteristics. There are a wide variety of surgical treatment options, yet proximal surgical ligation alone is not effective to treat AVM. Therefore, we see that the treatment may be performed by combining many options of surgery and interventions. AVM of the mandible should be treated at main hospitals where multidisciplinary treatment can be performed by experienced physicians.

References

- Theologie-Lygidakis N, Schoinohoriti o, Tzermpos F, Christopouslos P, Iatrou I. Management of Intraosseous Vascular Malformations of the Jaws in Children and Adolescents: Report of 6 Cases and Literature Review. J Oral Maxillofac Res. 2015; 6: e5.
- Fathi M, Manafi A, Ghenaati H, Mohebbi H. Large arteriovenous high-flow manibular malformation with exsanguinating dental socket haemorrhage: a case report. J Craniomaxillofac Surg. 1997; 25: 228-31.
- Svane TJ, Smith BR, Wolford LM, Pace LL. Arteriovenous malformation of the mandible and its treatment: a case report. Oral Surg Oral Med Oral Pathol. 1989; 67: 379-83.
- 4. Fan X, Qiu W, Zhang Z, Mao Q. Comparative study of clinical manifestation, plain-film radiography, and computed tomography scan in arteriovenous malformations of the jaws. Oral Arteriovenous malformation of the mandible SR Shailaja et al. Dentomaxillofacial Radiology Surg Oral Med Oral Pathol Oral Radiol Endod. 2002; 94: 503-509.
- Siu WWY, Weill A, Gariepy JL, Moret J, Marotta T. Arteriovenous Malformation of the Mandible: Embolization and Direct Injection Therapy. J Vasc Interv Radiol. 2001; 12: 1095-1098.
- Yoshiga K, Tanimoto K, Okui T, Kobayashi M. High-flow arteriovenous malformation of the mandible: treatment and 7-year follow-up. British J Oral Maxillofac Surg. 2003; 41: 348-350.
- Giaoui L, Princ G, Chiras J, Guilbert F, Bertrand JC. Treatment of vascular malformations of the mandible: a description of 12 cases. Int J Oral Maxillofac Surg. 2003; 32: 132-136.
- Siu WWY, Weill A, Gariepy JL, Moret J, Marotta T. Arterio-venous Malformation of the Mandible: Embolization and Direct Injection Therapy. J Vasc Interv Radiol. 2001; 12: 1095-1098.
- Corsten L, Bashir Q, Thornton J, Aletich V. Treatment of a Giant Mandibular Arteriovenous Malformation with Percutaneous Embolization Using Histoacrylic Glue: ACase Report. J Oral Maxillofac Surg. 2001; 59: 828-832.
- Persky MS, Yoo HJ, Berenstein A. Management of Vascular Malformations of the Mandible and Maxilla. Laryngoscope. 2003; 113: 1885-1892.
- Wu JK, Bisdorff A, Gelbert F, Enjolras O, Burrows PE, Mulliken JB. Auricular arteriovenous malformation: evaluation, management, and outcome. Plast Reconstr Surg. 2005; 115: 985-95.
- Slaba S, Herbreteau D, Jhaveri HS, Casasco A, Aymard A, Houdart E, et al. Therapeutic approach to arteriovenous malformations of the tongue. Eur Radiol. 1998; 8: 280-5.
- Yamamoto T, Kanamura N, Tsukitani K, Hori N, Iehara T, Fukushima Y, et al. Direct embolization for a life-threatening mandibular arteriovenous malformation by means of hypothermic cardio-pulmonary arrest. Kyoto Furitsu Ika Daigaku Zasshi. 1999; 108: 981-94.