

# Annals of Clinical and Medical Case Reports

Case Report

# Plasma Cell Granuloma of the Clavicle- A Rare Case Presentation

Akhtar K\*, Kamal M, Alam S and Sherwani RK

Department of Pathology, Aligarh Muslim University, India

Volume 2 Issue 1- 2019 Received Date: 04 Jan 2018 Accepted Date: 26 Jan 2019 Published Date: 04 Feb 2019

### 2. Keywords

Plasma cell granuloma; Clavicle; Histopathology

#### 1. Abstract

Plasma cell granuloma (PCG), also known as inflammatory pseudotumor, is a rare non neoplastic lesion. Although the etiology of the lesion is unclear, an altered antigen antibodyreaction have been implicated to play a role. Some authors consider PCG to be a result of inflammation following minor trauma or surgery. Others have reported cases of PCG associated with drug (amlodipine and cyclosporine) intake. Thus the etiology seems to be multifactorial. The lesion shows no sex predilection and may occur at any age. PCG is usually asymptomatic but can become symptomatic secondary to its size and location. Here we present a rare case of plasma cell granuloma of the clavicle. To the best of our knowledge plasma cell granuloma of the clavicle is the first case of PCG at this foci to be reported in literature till date.

### 3. Introduction

Plasma cell granuloma (PCG), also known as inflammatory pseudotumor, is a rare non neoplastic lesion comprised of a predominant polyclonal plasma cell infiltrate admixed with other inflammatory cells in a fibrovascular background [1]. PCG primarily occurs in lungs, but can be seen in other extrapulmonary locations as well which includes oral cavity, brain, kidney, stomach, heart and temporal bone [2-5].

In 1968, Bhaskar, Levin and Firch first reported the cases of gingival plasma cell granuloma [2]. Due to the rarity of plasma cell granuloma each new case should be reported in order to better understand its etiopathogenesis, treatment and prognosis.

Here we present a rare case of plasma cell granuloma of the clavicle. To the best of our knowledge plasma cell granuloma of the clavicle is the first case of PCG at this foci to be reported in literature till date.

## 4. Case Presentation

A 35-year old male presented with swelling on the medial end of right clavicle with history of difficulty in elevating right arm for last 3 months. On examination, the swelling was non tender with a smooth surface and well defined margins. It was firmin consistency and measured about 2 cm in diameter. The overlying skin had normal temperature as compared to surrounding area. There

was restriction of movement of arm during abduction along with pain. X-ray showed an osteolytic lesion on medial end of right clavicle (**Figure 1**).

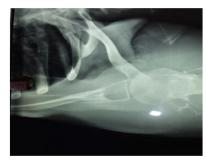

Figure 1: X-ray showed an osteolytic lesion on medial end of right clavicle. Fine needle aspiration cytology was done from the lesion and the smears showed plenty of small plasmacytoid cells in dispersed fashion. Wide excision biopsy from anterior approach was performed and the respected specimen was sent for histopathological examination. Grossly, the mass was globular and measured 2x3cm with irregular surface and presence of bony tissue. Microscopy revealed sheets and clusters of plasmacytoid cells in sheets having eccentrically placed nuclei, coarse condensed "clock-face" chromatin pattern and abundant cytoplasmadmixed with lymphocytes and histiocytes on the background of loose myxoid and collagenized stroma showing scattered fibroblasts and myofibroblastswith foci of Russell bodies (Figures 2,3). Mitotic figures or nuclear atypia were not seen. Immunostaining

Volume 2 Issue 1 - 2019 Case Report

for kappa and lambda light chains revealed a polyclonal plasma cell population.

Other tests for systemic myeloma were performed to rule out systemic myeloma. There was absence of any evidence of anemia, hypocalcaemia, hyperuricemia or nephropathy. The patient refused subsequent radiotherapy. Serum "M" protein was 4 g/L but on follow up of 6 month it was raised to 35 g/L. The bone marrow aspiration was normal initially but at 12 month follow-up, the patient developed systemic myeloma.

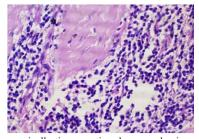

 $\label{eq:Figure 2: Microscopically tissue section shows predominance of plasma cells along with Russell bodies. Hematoxylin and Eosin <math>\times 40$  X.

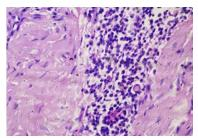

**Figure 3:** Microscopically tissue section shows predominance of plasma cells along with Russell bodies. Hematoxylin and Eosin ×40X.

#### 5. Discussion

The plasma cell granuloma is a rare non-neoplastic lesion reported for the first time in the literature by Bahadori and Lie bow in 1973 [5]. The etiology of PCG/Inflammatory Pseudo Tumor (IPT) is unknown. The histologic diversity has led to conflicting opinions regarding the inflammatory or neoplastic nature of this lesion. The finding of human herpesvirus-8 DNA sequences and over expression of human interleukin [6] and cyclin D1 has been recently reported in seven cases [6]. Although the etiology of the lesion is unclear, an altered antigen antibody reaction have been implicated to play a role [7]. A number of studies have shown an association of the Epstein-Barr virus with PCG, suggesting its possible role in the etiopathogenes is of the lesion [8]. Some authors consider PCG to be a result of inflammationfollowing minor trauma or surgery [9,10]. Hence postinflammatory reactive process could be another possible etiology. There have been reported cases of PCG associated with drug (amlodipine and cyclosporine) intake [11,12]. Thus the etiology seems to be multifactorial. The lesion shows no sex predilection and may occur at any age [4]. WHO (World Health Organization) Classification of Tumours of Soft Tissue and Bone still places PCG under IMT or inflammatory pseudotumor due to the rarity of the lesion and

lack of extensive research; however, PCG in the lung should not be used as a synonym for IMT as per WHO [5-8].

PCG is usually asymptomatic but can become symptomatic secondary to its size and location. Diagnostic of PCG can be a challenge as these lesions may mimic malignancy and may even destroy the surrounding tissue [13,14]. It is crucial to perform histopathologic and immunochemical evaluation of the lesion to distinguish PCG from other pathological entities like plasmacytomas or lymphomas that have a poor prognosis. Plasma cell granuloma is a rare

tumor like lesion characterized histologically by fascicles of spindle mesenchymal cells admixed withchronic inflammatory cells predominantly plasma cells. It has various components like fibroblasts, myofibroblasts, inflammatory cells (plasma cells, lymphocytes, histiocytes, mast cells and eosinophils). The stroma is collagenous and/or myxoid. All these components are arranged in varying proportions and thus create a marked histological diversity. Depending upon the predominant components, it has various nomenclatures like plasma cell granuloma, plasma cell pseudotumor, inflammatory pseudotumor, inflammatory my fibroblastic tumor, and myofibrohistiocytic proliferation [8,9].

Polyclonality of plasma cells in plasma cell granuloma is the most important factor distinguishing it from plasmacytoma [11]. Inplasmacytoma, there are diffuse sheets of neoplastic, variably differentiated, monoclonal plasma cells. Mitotic activity and amyloid deposition may be present and the inflammatory cells are very sparse [13,14]. PCG/IPT may be misinterpreted by the pathologists as nodular fasciitis, fibromatosis, fibrosarcoma or plasmacytoma. Nodular fasciitis is characterized histologically by the presence of loose myxoid matrix containing short linear curved fascicles of spindle cells. Fibromatosis usually occurs in young adults and it is characterized histologically by broad interlacing fascicles of mature fibroblasts with a variable degree of collagenisation. An inflammatory component is absent. PCG needs to be distinguished from the recently described follicular dendritic cell tumor, which runs an indolent course with a tendency of local recurrence. It can closely mimic inflammatory pseudotumor with whorls or fascicles of plump spindle cells in an inflammatory background of lymphocytes and histiocytes. In contrast, plasma cells constitute a significant proportion of the chronic inflammatory cells in inflammatory pseudotumor. The distinction can be established by the positive staining for CD21, Ber-MAC-DRC, and Ki-M4 in follicular dendritic cell tumor [8,9].

Treatment of PCG consists of complete surgical resection, although, radiotherapy and/or steroid have been tried with success in some patients where the lesion was unrespectable [15]. PCG is considered to be a benign, nonrecurring condition, however,

Volume 2 Issue 1 - 2019 Case Report

local aggressiveness, and recurrences may affect the prognosis of the disease [9,10].

## 6. Conclusion

Plasma cell granuloma is a rare non-neoplastic lesion, the exact etiopathogenesis and prognosis of which is yet to be known. The gross and microscopic similarities to other spindle cell tumors can also be misinterpreted as those of a more aggressive lesion. So awareness of PCG and its distinctive morphologic features is important in avoiding the misdiagnosis. It is essential to distinguish PCG from other poor prognostic mimikers to avoid unnecessarily aggressive treatment.

## Reference

- 1. Buccoliero AM, Caldarella A, Santucci M, Ammannati F, Mennonna P, Taddei A, et al. Plasma cell granuloma Anenigmatic lesion: Description of an extensive intracranial case and review of the literature. Arch Pathol Lab Med. 2003;127(4): 220-3.
- 2. Urschel JD, Horan TA, Unrach HW. Plasma cell granuloma of the lung. J Thorac Cardiovasc Surg. 1992; 104(4): 870-5.
- 3. Tresser N, Rolf C, Cohen M. Plasma cell granulomas of the brain: Pediatric case presentation and review of the literature. Child Nerv Syst. 1996; 12(1): 52-7.
- 4. Soares J, Maura Nunes JF, Sacadura J. Plasma cell granuloma of the tongue-Report of a case. Histopathol. 1987; 2: 199-201.
- 5. Phadnaik MB, Attar N. Gingival plasma cell granuloma. IndJ Dent Res. 2010; 21: 460-2.
- 6. Arber DA, Kamel OW, Van De Rijn M, Davis RE, Medeiros LJ, Jaffe ES, et al. Frequent presence of the Epstein-Barr virus in inflammatory pseudotumor. Hum Pathol. 1995; 26(10): 1093-8.
- 7. Manohar B, Bhuvaneshwari S. Plasma cell granuloma of gingiva. J Ind-SocPeriodontol. 2011; 15: 64-6.

- 8. Vishnudas B, Sameer Z, Shriram B, Rekha K. Amlodipine induced plasma cell granuloma of the gingiva: A novel case report. J Nat SciBiol Med. 2014; 5: 472-6.
- 9. Kim YS, Lee SK. Immunohistochemical observation of plasma cell granuloma in intraoral chronic inflammatory lesions. J Korean Assoc Maxillofac PlastReconstr Surg. 2011; 33: 26-31.
- 10. Jeyaraj P, Naresh N, Malik A, Sahoo NK, Dutta V. A rare case of gingival plasma cell granuloma of the gingiva masqueradingas a gingival epulis. Int J Dis Disord. 2013; 1: 16-9.
- 11. Coffin CM, Fletcher JA. Inflammatory myofibroblastictumour. In: Fletcher CDM, Bridge JA, Hogendoorn PCW, Mertens F, eds. WHO Classification of Tumours of Soft Tissue and Bone, 4th ed. Lyon, France, IARC. 2013; 83-4.
- 12. Borezuk A, Coffin C, Fletcher CDM. Inflammatory myofibroblastic tumor. In: Travis WD, Brambilla E, Burke AP, Marx A, Nicholson AG, eds. WHO Classification of Tumours of the Lung, Pleura, Thymus and Heart. 4th ed. Lyon, France, IARC Press. 2015, 121-22.
- 13. Amitkumar BP, Alka VG, Dhaneshwar NL, Rakhi VJ. Gingival Plasma cell granuloma. Dent Res J. 2012; 9(6): 816-20.
- 14. Ajibade DV, Tanaka IK, Paghda KV, Mirani N, Lee HJ, Jyung RW. Inflammatory pseudotumor (plasma cell granuloma) of the temporal bone. Ear Nose Throat J. 2010; 89(7): 1-13.
- 15. Forcucci J, Butler-Williams S, Miller N, Lazarchick J. Plasma Cell Granuloma: An Entity within the Spectrum of IgG4-Related Disease. Ann Clin Lab Sci. 2015; 45(3): 340-3.

http://www.acmcasereports.com/