Annals of Clinical and Medical Case Reports

ST-elevation in lead aVR: Is it an emergency?

Anand Reddy Maligireddy, Muiz Khan Tareen^{*}, Sahithi single vessel chronic RCA occlusion. Sharma, Haseeb Khan Tareen, Minako Katayama and Hari P. Chaliki

Mayo Clinic, Department of Cardiovascular Medicine, Scottsdale, Arizona, USA

*Corresponding Author:

Muiz Khan Tareen

Mayo Clinic, Department of Cardiovascular Medicine, Scottsdale, Arizona, USA

Received Date: 15 Feb 2025 Accepted Date: 19 Feb 2025 Published Date: 24 Feb 2025

Citation:

Muiz Khan Tareen. ST-elevation in lead aVR: Is it an emergency?. Annals of Clinical and Medical Case Reports 2025; 14: 1-3

1. Abstract

A 63-year-old male with moderate to severe aortic stenosis (AS) underwent a treadmill exercise test as part of his evaluation, which revealed ST-segment elevation of more than 5 mm in leads aVR and V1. This finding is typically associated with significant stenosis of the left main coronary artery (LMCA) or proximal left anterior descending artery (LAD). However, the patient's emergent cardiac catheterization showed only a 20% lesion in both the LMCA and LAD, with a total occlusion of the right coronary artery (RCA). This case highlights a unique scenario where moderate-severe aortic stenosis, in combination with chronic total occlusion of the RCA, leads to ST-segment elevation in lead aVR, despite the absence of significant stenosis in the proximal left coronary arteries. This case emphasizes that aortic stenosis, particularly when accompanied by chronic occlusion of the RCA, can cause changes in the electrocardiogram that are typically linked to left coronary artery disease, helping clinicians understand the broader range of causes behind aVR ST-segment elevation.

2. Background

Diffuse ST-segment depression with ST-segment elevation in lead aVR is traditionally associated with stenosis of either LMCA or proximal LAD, which is associated with higher 30-day mortality[1,2]. A wide-ranging of other etiologies such as acute pulmonary embolism, severe anemia, tachyarrhythmia, coronary vasospasms and takotsubo cardiomyopathy may present as STsegment elevation in lead aVR [3-5].

3. Objective

To describe aVR ST-Elevation caused by aortic stenosis with

4. Case Report

A 63-year-old male presented for routine evaluation of known AS with atypical chest symptoms. The cardiovascular examination was significant for late peaking systolic murmur best heard at the right upper sternal border and diminished second heart sound. Past medical history was significant for aortic valve (AV) disease, hyperlipidemia, and smoking.

Transthoracic echocardiogram revealed moderate to severe calcific AS and mild–moderate aortic regurgitation with AV area of 1.32 cm² and AV mean gradient of 35 mmHg and normal left ventricular ejection fraction (Figure: 1, Video:1).

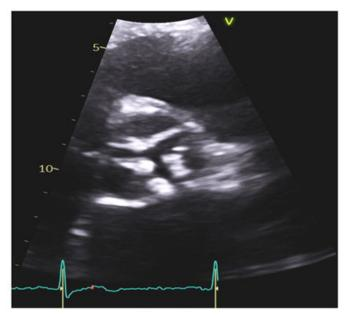

Figure 1: Transthoracic echocardiography showing aortic valve in parasternal short axis view.

The next day, treadmill stress ECG test was performed to evaluate atypical chest symptoms using Bruce protocol. The patient exercised for 8.53 minutes achieving 98% predicted functional aerobic capacity. Peak blood pressure and heart rate were 197/77 mmHg and 142 beats per minute, respectively. The test revealed ST-segment elevation of > 5mm in aVR lead and V1 lead with multi lead ST-segment depression during the stress test (Figure: 2). The test was terminated due to significant ST-segment changes. The patient did not have any symptoms during the test.

Annals of Clinical and Medical Case Reports

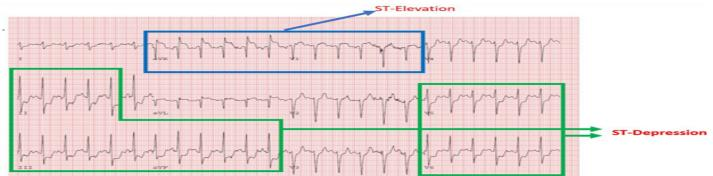

Figure 2: Treadmill Exercise stress test ECG showing ST-segment elevation of >5mm in aVR lead and V1 lead with ST-depression in inferior-lateral leads during the peak phase

The ST elevation in aVR lead to raised concern for left main disease and the patient underwent emergent cardiac catheterization. The Exercise ECG testing in patients with significant AS not emergent cardiac catheterization demonstrated 20% discrete lesion infrequently can cause ST segment depression due to left of both LMCA and LAD with total occlusion of right coronary ventricular hypertrophy. But ST-elevation is not common [7]. We artery (RCA). This was also confirmed by Fractional flow reserve present an unusual case with moderately severe AS with single (FFR) (Figure: 3, Video: 2).

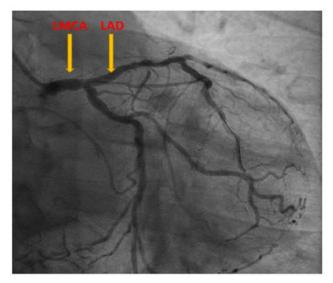

Figure 3: Cardiac catheterization demonstrating 20% discrete lesion of both LMCA and LAD.

Despite absence of symptoms, given marked ECG changes, the 1. patient underwent AV replacement without coronary artery bypass grafting (CABG). Follow-up stress ECG four months after surgery didn't show any ischemic findings.

5. Discussion

Frequently, ST-elevation in lead aVR is associated with stenosis ². of either LMCA or proximal LAD and higher 30-day mortality [1, 2]. The lead aVR due to its unique alignment, allows it to record electrical activity from the right upper portion of heart, including the basal ventricular septum and right ventricular outflow tract. The basal ventricular septum is supplied by the proximal LAD 3. through first septal perforator artery, so infarction of this region would indicate involvement of the either LMCA or proximal LAD [6].

vessel RCA disease who showed ST-elevation in lead aVR during the stress testing. We thought that stress ECG changes seen in this patient could have been due to global left ventricular ischemia in the setting of moderate-severe AS with RCA occlusion. This was supported by the negative stress ECG test performed four months after the valve replacement surgery without CABG.

This case report will help clinicians to understand how AS can cause aVR ST-segment elevation without significant stenosis of proximal left coronary arteries.

6. Financial support and sponsorship

This publication was supported and/or by Mayo Clinic Arizona Cardiovascular Clinical Research Center (MCA CV CRC). We are thankful for their generous support. Contents of this publication are solely the responsibility of the authors and do not necessarily represent the official views of the MCA CV CRC.

References

- Yamaji H, Iwasaki K, Kusachi S, Murakami T, Hirami R, Hamamoto H, et al. Prediction of acute left main coronary artery obstruction by 12-lead electrocardiography. ST segment elevation in lead aVR with less ST segment elevation in lead V(1). J Am Coll Cardiol. 2001; 38(5): 1348-54. Epub 2001/11/03. doi: 10.1016/s0735-1097(01)01563-7. PubMed PMID: 11691506.
- Wong C-K, Gao W, Stewart RAH, French JK, Aylward PEG, White HD, et al. The prognostic meaning of the full spectrum of aVR ST-segment changes in acute myocardial infarction. European Heart Journal. 2011; 33(3): 384-92. doi: 10.1093/ eurheartj/ehr301.
- Ko W, Hurng G, Zhou R, Dai X. A Systematic Approach to Evaluate Patients Presenting With ST-Segment Elevation in Lead aVR: A Case Series. Cureus. 2020; 12(11): e11800. Epub 2021/01/08. doi: 10.7759/cureus.11800. PubMed PMID: 33409045; PubMed Central PMCID: PMCPMC7779149.

Annals of Clinical and Medical Case Reports

- 4. Kukla P, McIntyre WF, Fijorek K, Mirek-Bryniarska E, Bryniarski L, Krupa E, et al. Electrocardiographic abnormalities in patients with acute pulmonary embolism complicated by cardiogenic shock. Am J Emerg Med. 2014; 32(6): 507-10. Epub 2014/03/08. doi: 10.1016/j.ajem.2014.01.043. PubMed PMID: 24602894.
- Rostoff P, Latacz P, Piwowarska W, Konduracka E, Bolech A, Zmudka K. Transient ST-segment elevation in lead aVR associated with tako-tsubo cardiomyopathy. Int J Cardiol. 2009; 134(3): e97-e100. Epub 2008/03/29. doi: 10.1016/j. ijcard.2008.01.003. PubMed PMID: 18372055.
- Uthamalingam S, Zheng H, Leavitt M, Pomerantsev E, Ahmado I, Gurm GS, et al. Exercise-induced ST-segment elevation in ECG lead aVR is a useful indicator of significant left main or ostial LAD coronary artery stenosis. JACC Cardiovasc Imaging. 2011; 4(2): 176-86. Epub 2011/02/19. doi: 10.1016/j.jcmg.2010.11.014. PubMed PMID: 21329903.
- Redfors B, Pibarot P, Gillam LD, Burkhoff D, Bax JJ, Lindman BR, et al. Stress Testing in Asymptomatic Aortic Stenosis. Circulation. 2017; 135(20): 1956-76. Epub 2017/05/17. doi: 10.1161/circulationaha.116.025457. PubMed PMID: 28507251.